

TALC AND CARCINOMA OF THE OVARY AND CERVIX 269

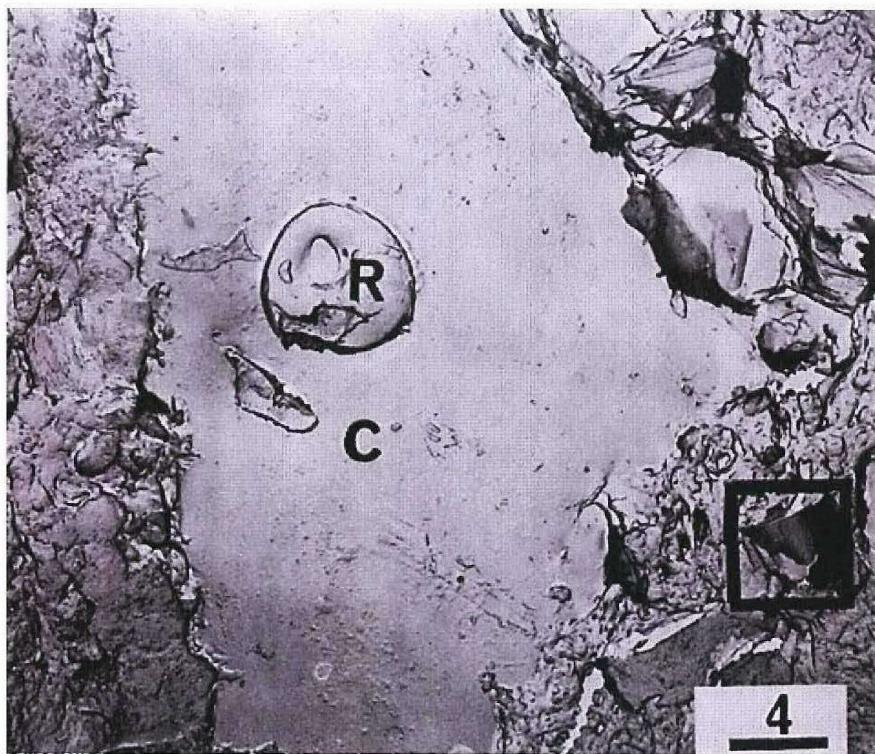

FIG. 4

Micrograph of tissue from a squamous-cell carcinoma of the cervix from a 62-year-old female. C—capillary, R—red cell. The particle of talc can be seen in the wall of the capillary. ($\times 3500$.)

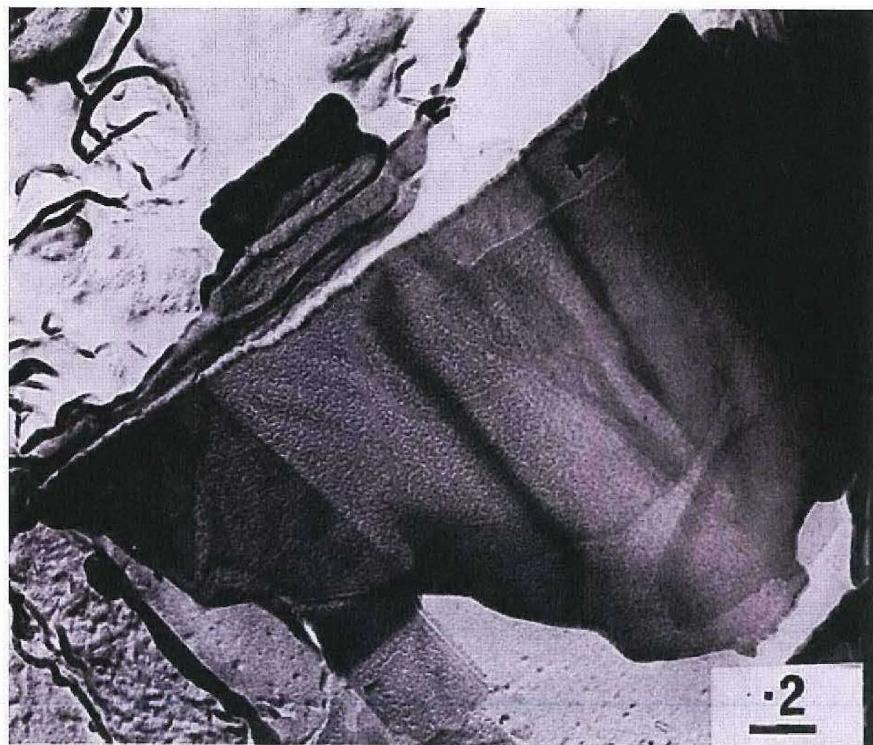

FIG. 5

A higher magnification of the talc particles outlined in Fig. 4. The typical decoration pattern is shown. ($\times 40\,000$.)

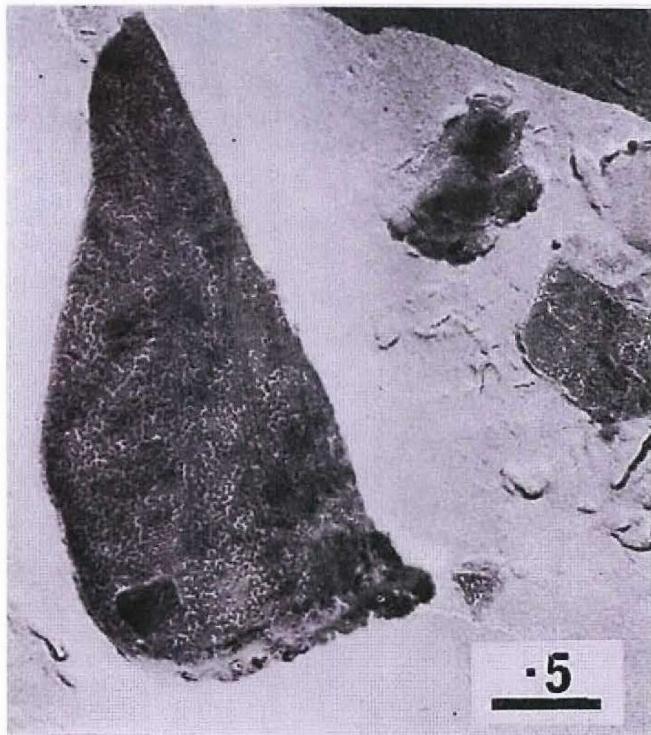

FIG. 6
Talc particles found in tissue from a pneumoconiotic lung. ($\times 30\,000$.)

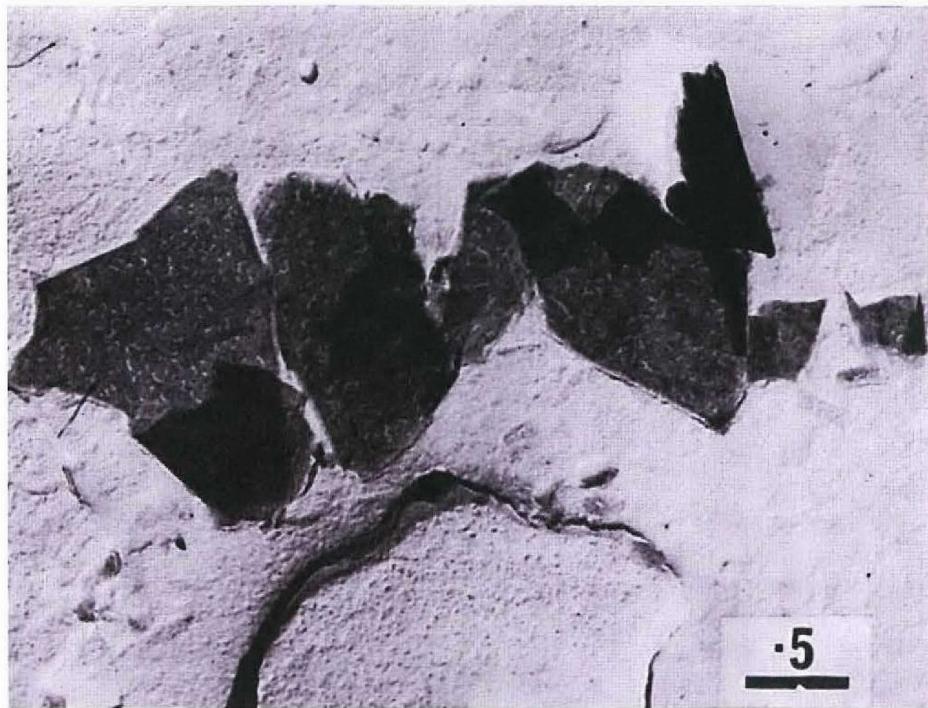

FIG. 7
Micrograph from the deepest part of an extensive papillary adenocarcinoma entirely replacing the endometrium in a 58-year-old woman, 8 years postmenopausal. Both ovaries were enlarged by hilar metastases, showing histological features similar to the primary endometrial lesion. Numerous talc particles were found in the primary endometrial carcinoma, but none in the metastatic ovarian tumours. ($\times 26\,000$.)

TALC AND CARCINOMA OF THE OVARY AND CERVIX 271

approximately 50 per cent of the cervical tumours examined (12 of 21) but it must be realized that these particles are extremely minute, often with the dimensions of viruses, and only small regions of the tumour tissue could be studied. Approximately ten replication "stripings" for electron-microscope examination are usually taken from each thin section of the tissue. Figure 6 illustrates the use of the technique in the examination of pneumoconiotic lung tissue from a patient whose industrial history indicated long exposure to Norwegian talc.

Many particles of talc were found concentrated in the deeper layers of a primary carcinoma of the endometrium (Fig. 7) whereas extensive studies of a secondary tumour in the ovary in the same patient did not show the presence of talc. Application of the technique to "normal" ovarian tissue removed from patients with breast cancer has also shown talc particles in 5 of 12 such tissues studied. Extensive study at high magnification with the electron microscope is, however, required for evaluation of a replica and particles could easily be missed.

The application of electron-microscope micro-analysis (EMMA-AEI, Harlow, England) to the particles extracted by the replication technique has provided preliminary evidence that the crystals contain magnesium and silicon, talc being a magnesium silicate.

DISCUSSION

The possibility that the increasing incidence of carcinoma in western society may be related to a corresponding increase in the use of asbestos (Graham and Graham, 1967) is of interest, especially with regard to pleural and peritoneal mesotheliomas in workers exposed to crocidolite asbestos in industry (Wagner *et al.*, 1960; Elwood and Cochrane, 1964). There have been a number of reports about the relationship between asbestos and carcinogenesis (Smith *et al.*, 1965; Jacob and Anspach, 1965). However, the identification of asbestos fibres within tissue is extremely difficult. Fine particles embedded within tumour tissue are usually beyond the limits of resolution of the optical microscope, and tissue incineration, followed by electron microscopy of the isolated particles, may be unreliable if chemical changes are

induced by the procedure. Using normal light microscopy, identification of asbestos particles is based on the presence of characteristic ferritin bodies on some of the fibres, although these cannot easily be distinguished from similar bodies around elastin fibres (Henderson *et al.*, 1970). This procedure may not, however, be as unreliable as the use of polarized light for the demonstration of brightly illuminated "birefringent crystals of asbestos".

The replication technique (Henderson, 1969) failed to show asbestos fibres in the ovarian neoplasms studied. On the other hand, there was good evidence for the presence of talc, often indistinguishable from anthophyllite asbestos, within the ovarian tissue. (Anthophyllite is converted naturally to talc.) The talc particles were found localized deep within tumour tissues, and not universally dispersed throughout the tumour. The talc particles in the ovary were generally much smaller than those found in the tissue from the tumours of the cervix.

The relationship between asbestos and mesotheliomas appears well established, and the replication technique has provided unequivocal evidence for the presence of fibres within such tumours. This technique has also produced evidence for the presence of talc in tissue from pneumoconiotic lungs of a patient with an industrial history of exposure to Norwegian talc (Henderson *et al.*, 1970). The presence of mica, kaolin and asbestos fibres were also identified in tissue from these pneumoconiotic lung tissue.

Although it is impossible to incriminate talc as a primary cause of carcinomatous changes within either the cervix or the ovary on the preliminary observations described here, the possibility that talc may be related to other predisposing factors should not be disregarded and further investigations are obviously required.

ACKNOWLEDGEMENTS

The authors gratefully acknowledge the generous financial support of the Tenovus Organization. They also thank Dr. J. W. Dobbie, Department of Pathology, Royal Infirmary, Glasgow, for supplying a number of tissue sections, and also Mr. D. E. Evans, Department of Geology, National Museum of Wales, for the natural minerals required for reference purposes.

272 HENDERSON, JOSLIN, TURNBULL AND GRIFFITHS

REFERENCES

- Elwood, P. C., and Cochrane, A. L. (1964): *British Journal of Industrial Medicine*, **21**, 304.
- Graham, J., and Graham, R. (1967): *Environmental Research*, **1**, 115.
- Henderson, W. J. (1969): *Journal of Microscopy*, **89**, 369.
- Henderson, W. J., Gough, J., and Harse, J. (1970): *Journal of Clinical Pathology*, **23**, 104.
- Henderson, W. J., Harse, J., and Griffiths, K. (1969): *European Journal of Cancer*, **5**, 621.
- Jacob, G., and Anspach, M. (1965): *Annals of New York Academy of Sciences*, **132**, 536.
- Keal, E. E. (1960): *Lancet*, **2**, 1211.
- Smith, W. E., Miller, L., Elsasser, R. E., and Hubert, D. D. (1965): *Annals of New York Academy of Sciences*, **132**, 456.
- Wagner, J. C., Sleggs, C. A., and Marchand, P. (1960): *British Journal of Industrial Medicine*, **12**, 260.